

.....

RESTAURACIÓN UNITARIA SECTOR POSTERIOR I

.....

Dr. Leví Cuadrado

A decorative graphic in the bottom-left corner consisting of overlapping curved shapes in light teal and light blue, separated by a white space.

Extracción de la pieza

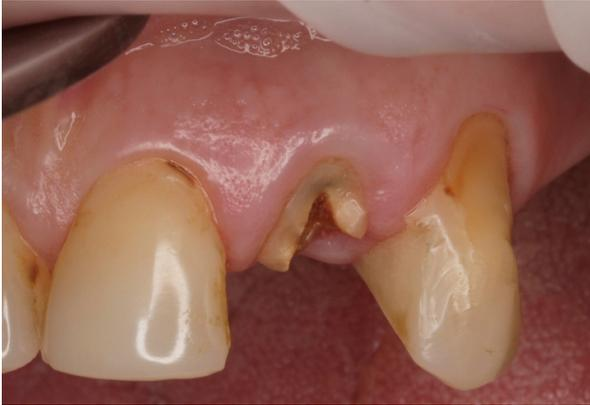

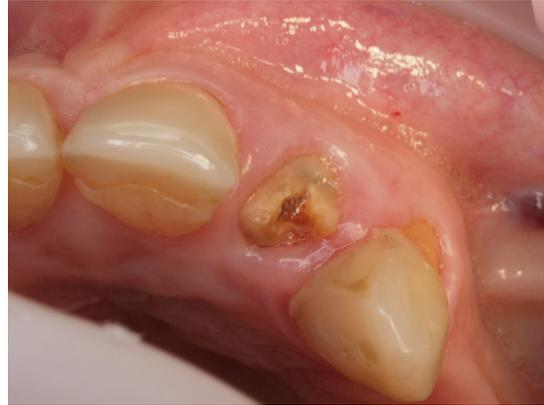

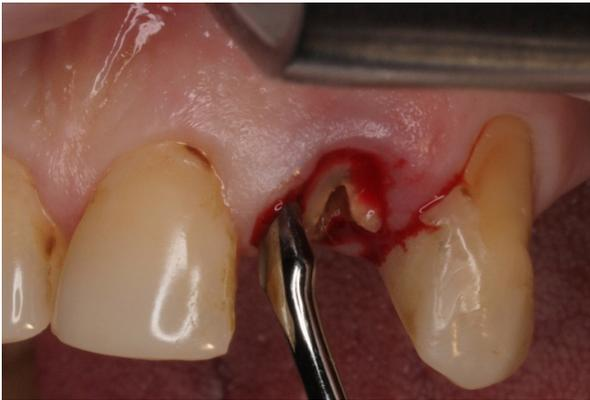

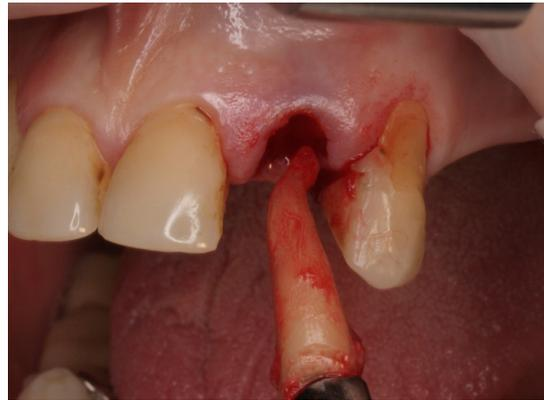

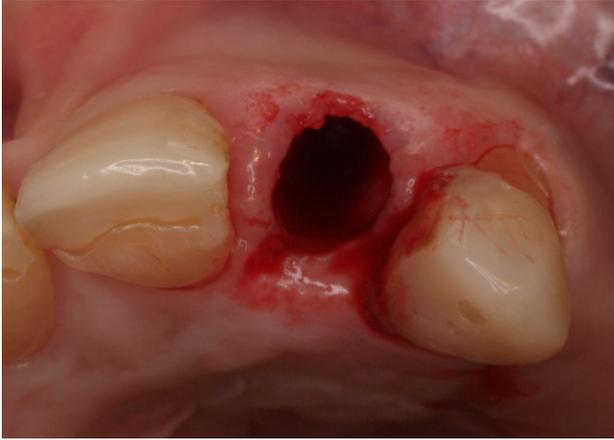

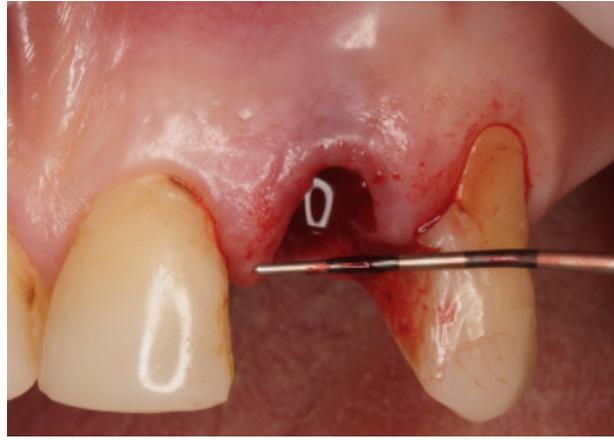

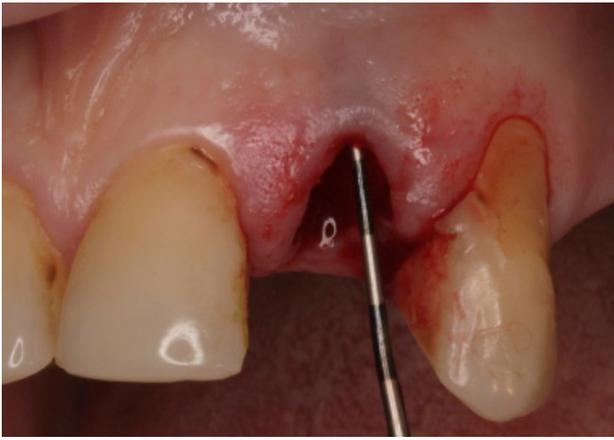

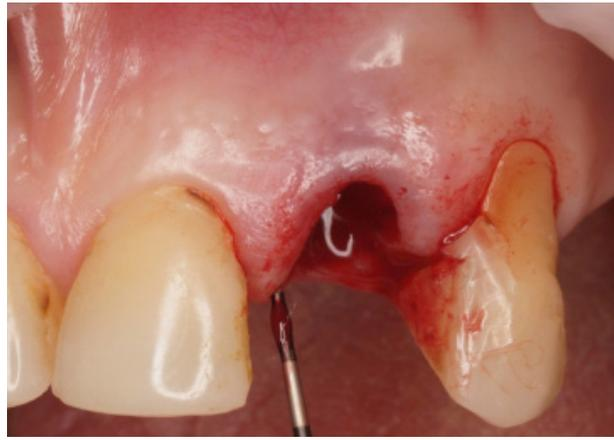

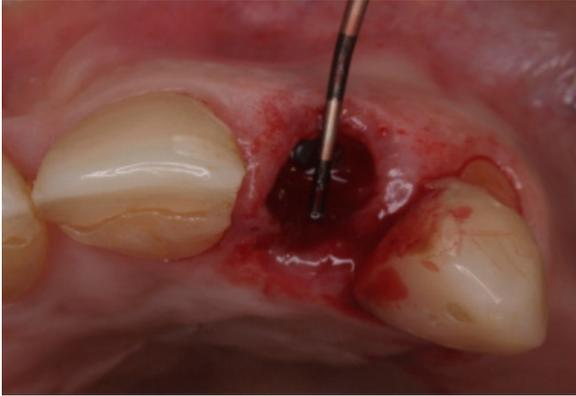

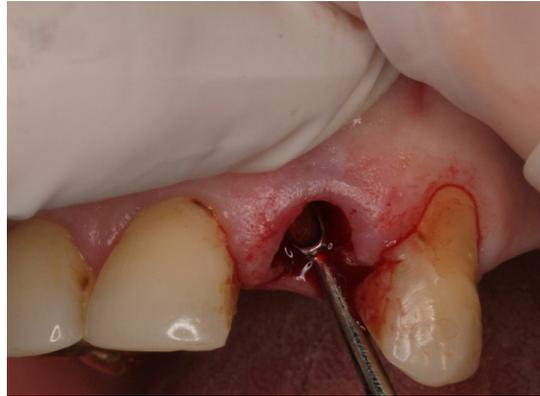

Inserción del implante











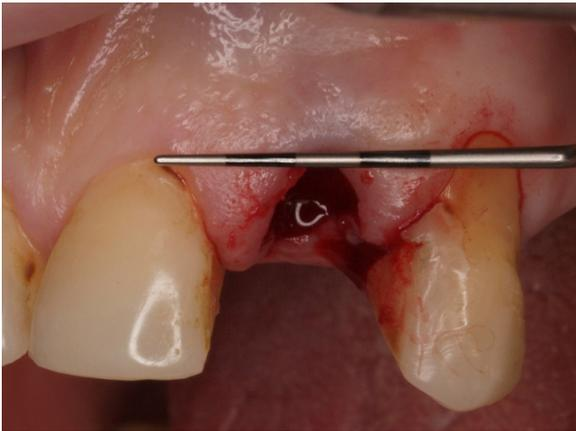

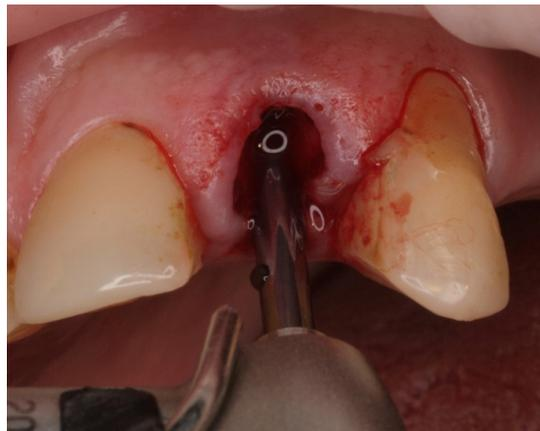

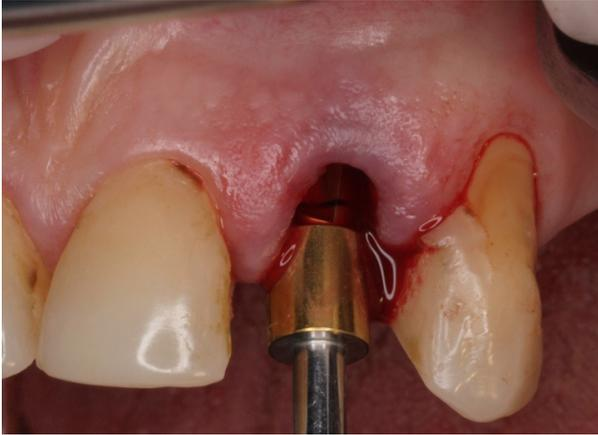

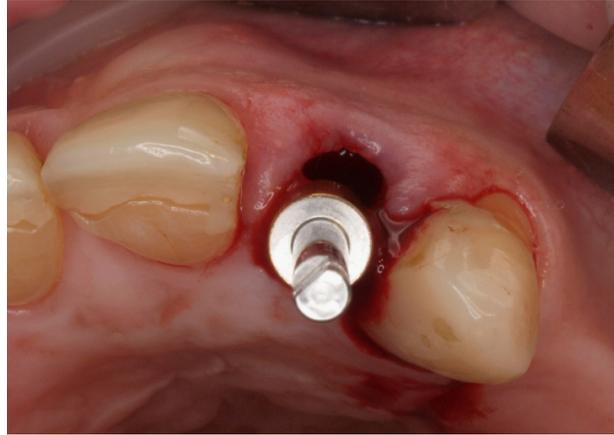

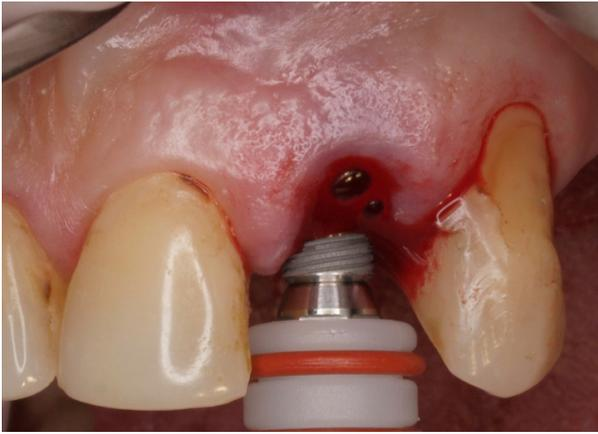

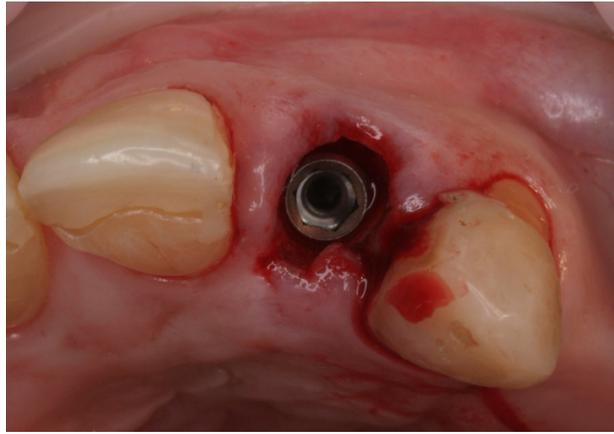

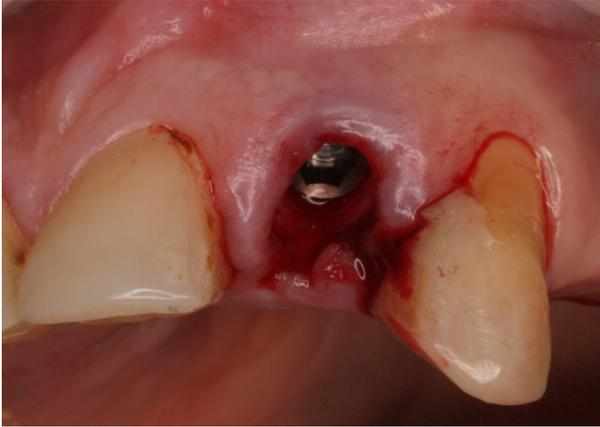

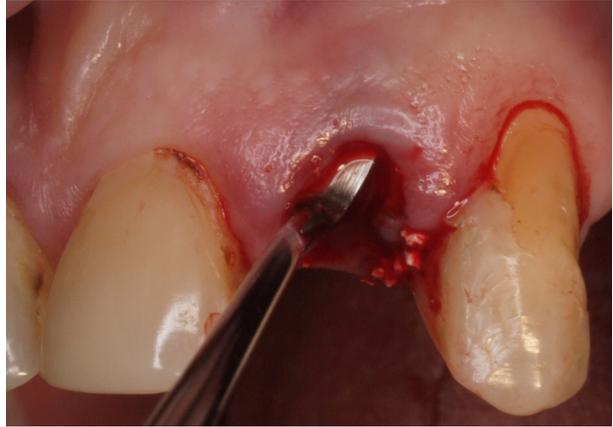

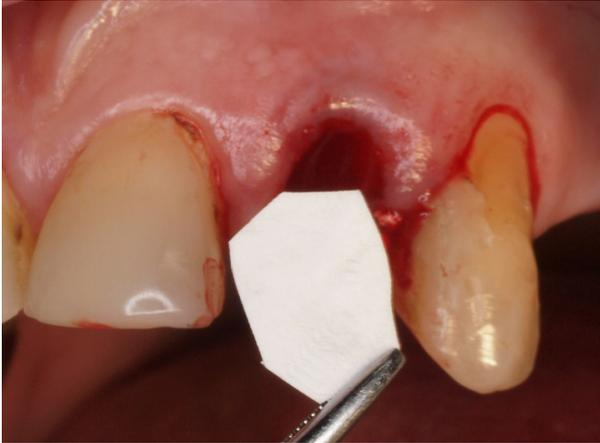

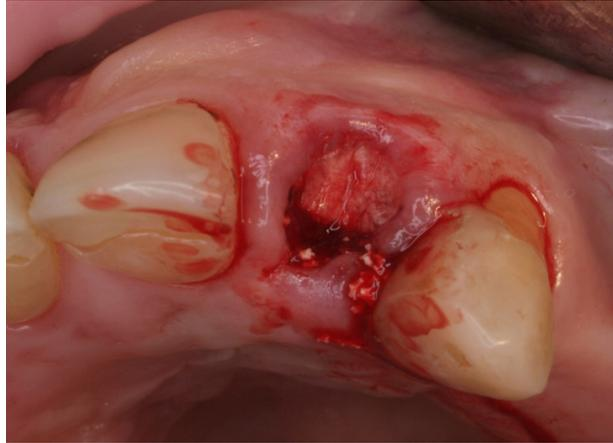

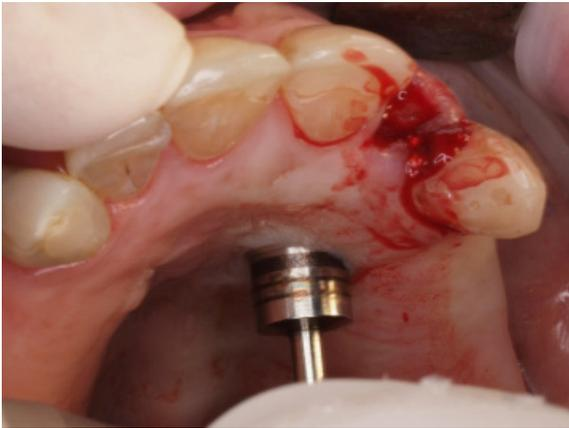

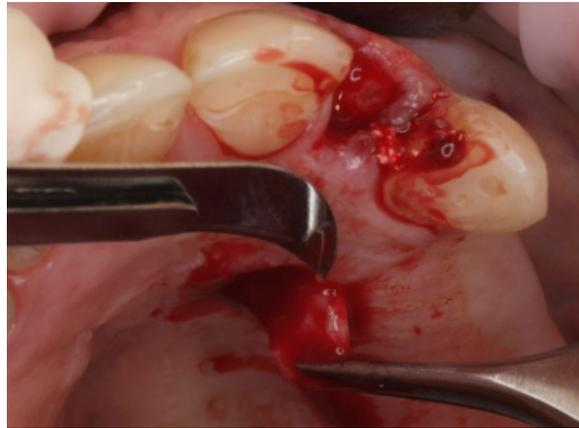

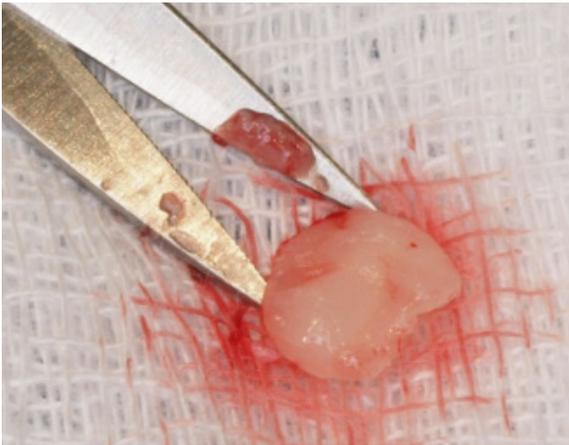

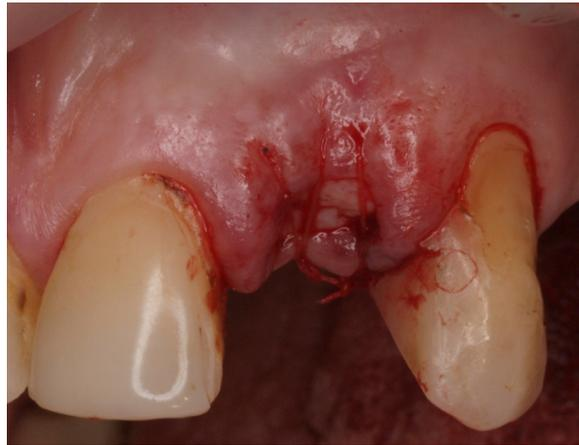

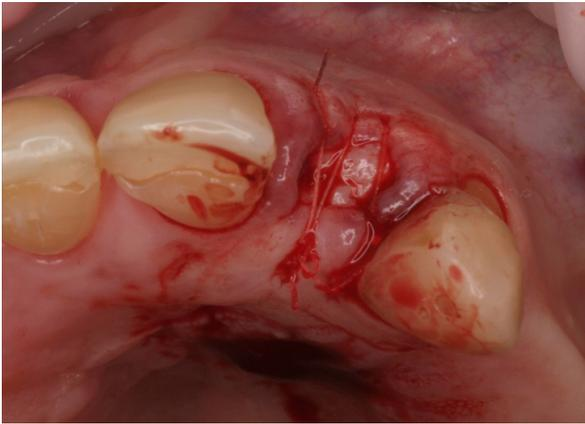

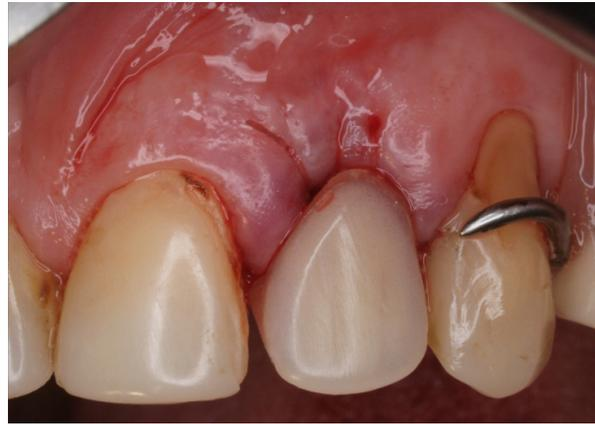

Revisión a los 7 días

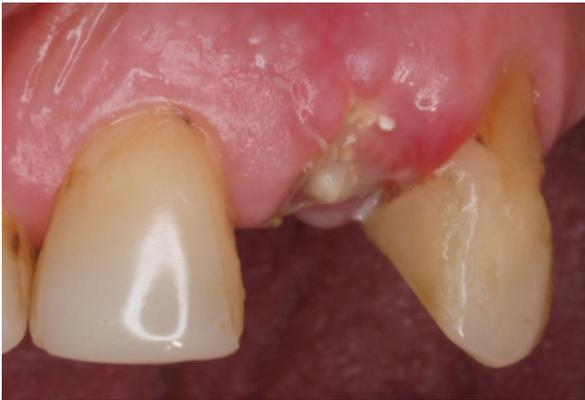

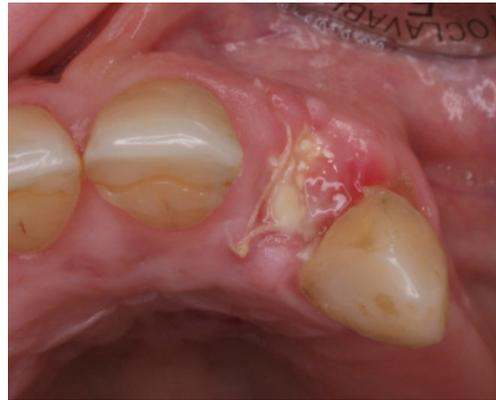

Revisión a los 2 meses

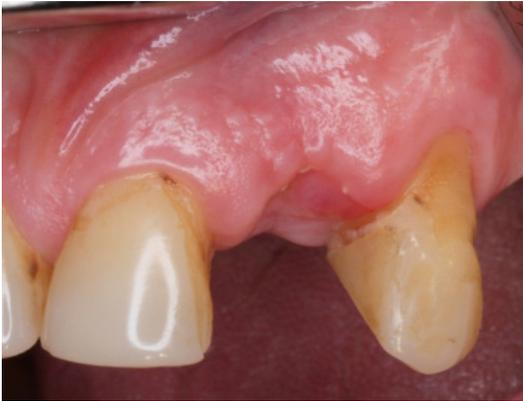

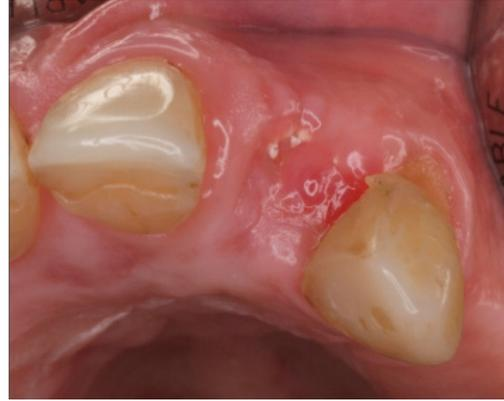

Revisión a los 3 meses

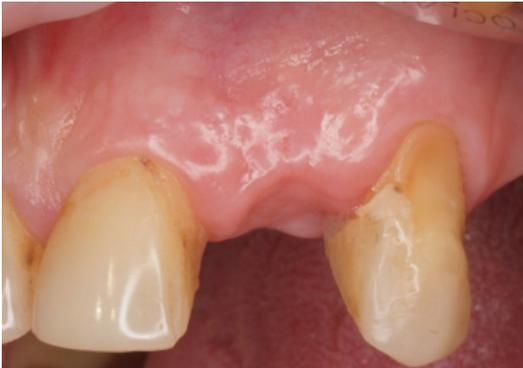

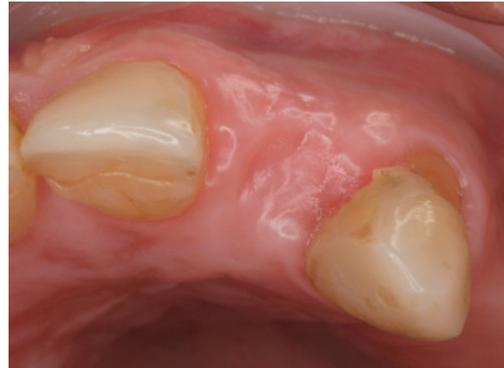

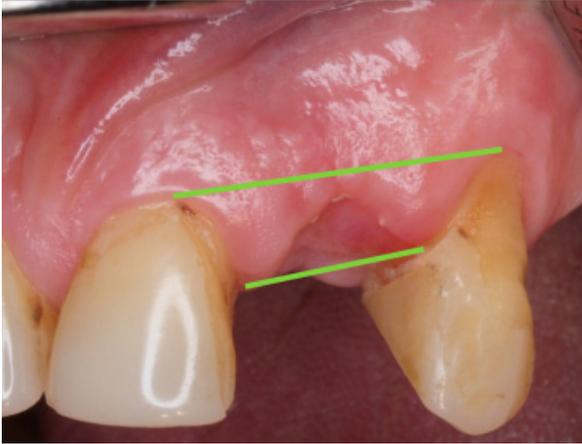

2 meses

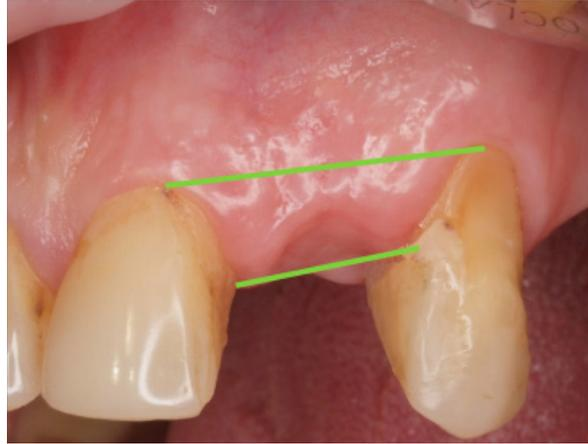

3 meses

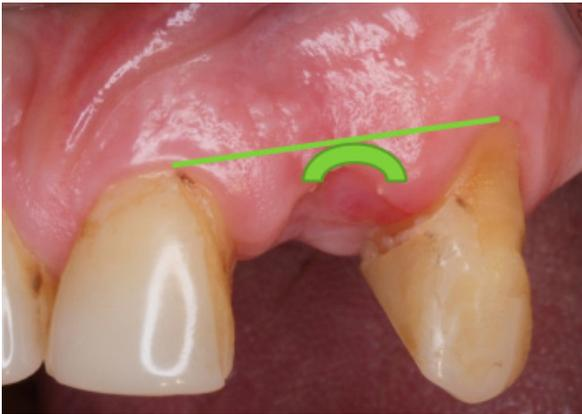

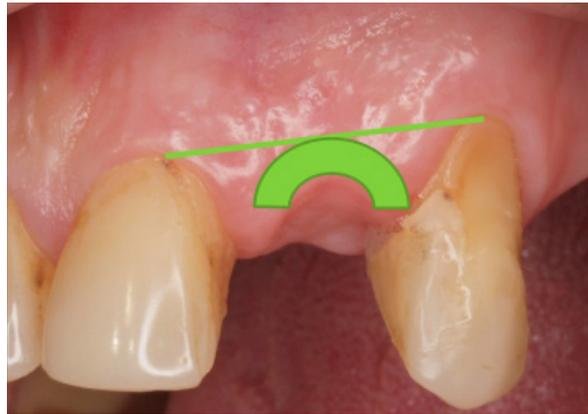

Técnica de aumento de papila





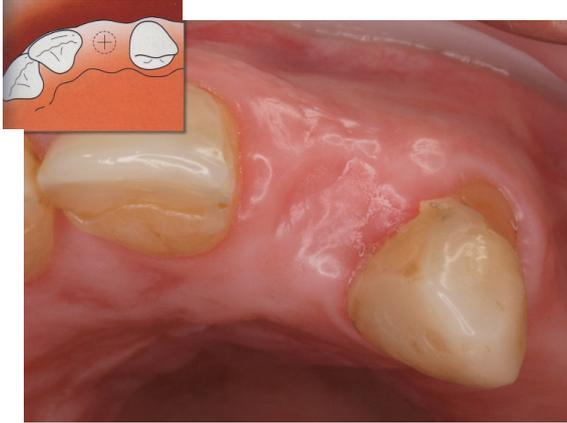

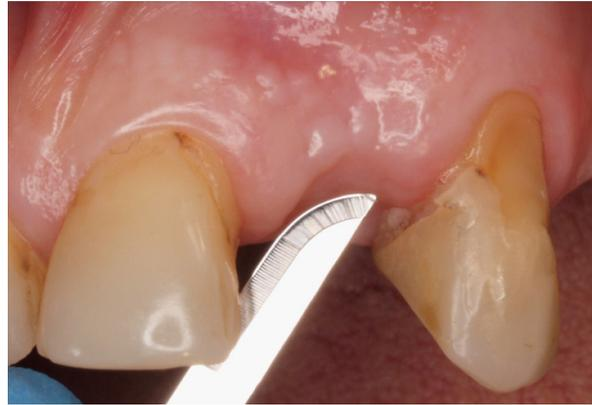

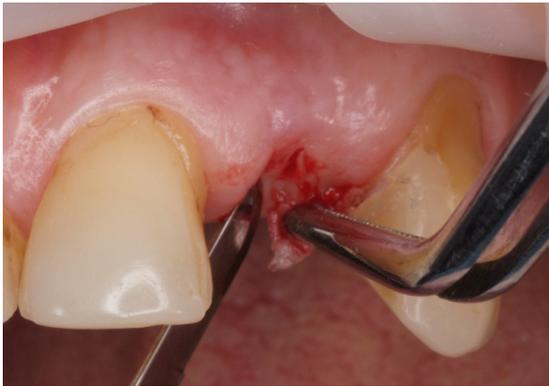

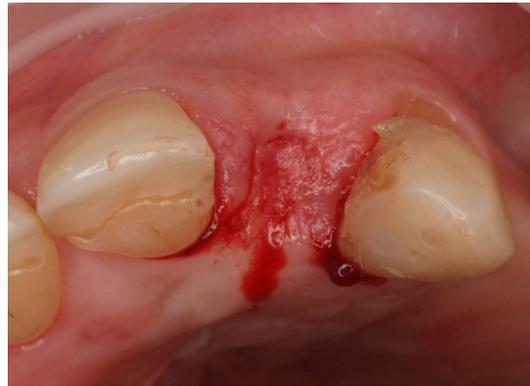

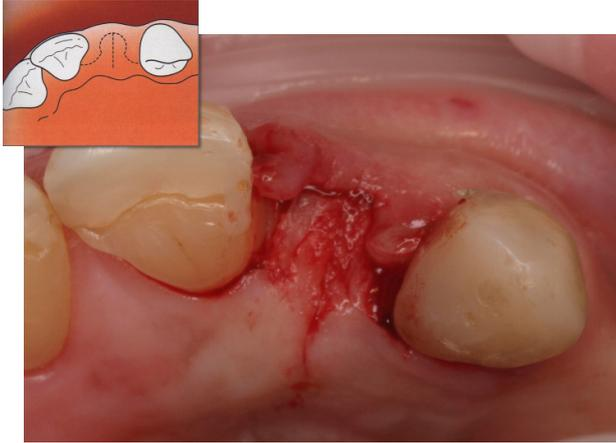

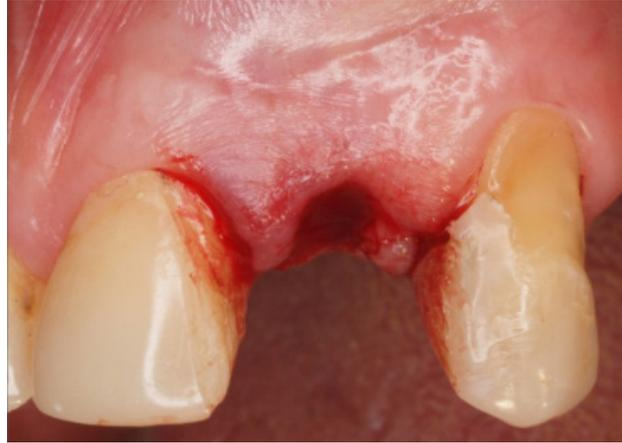

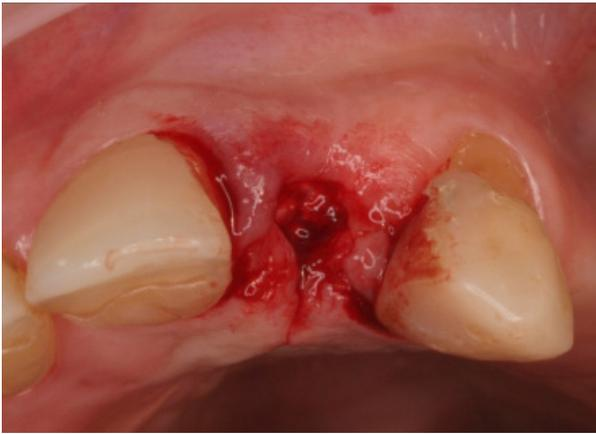

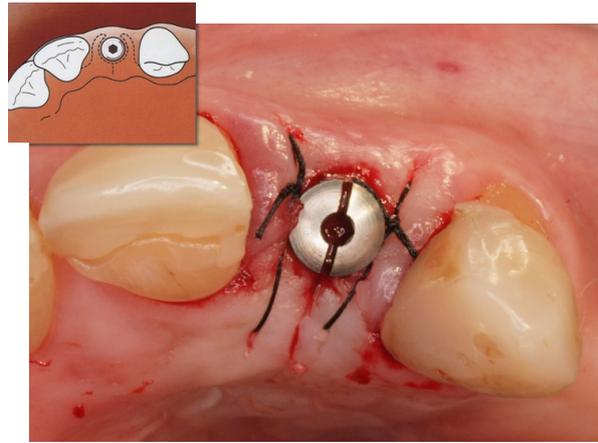

Prequirúrgica



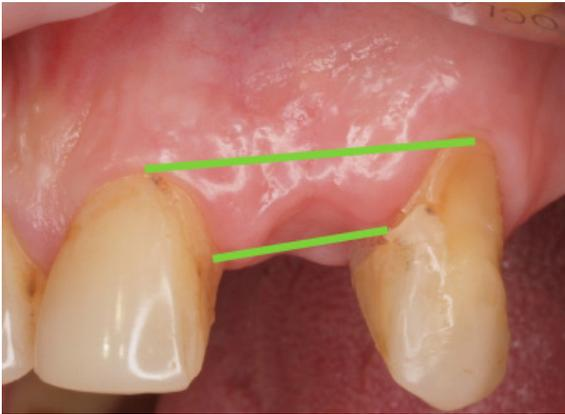

Postquirúrgica

